ORIGINAL RESEARCH ARTICLE

Does transbronchial lung cryobiopsy give useful information in asthmatic patients?

Sara Colella^{1*}, Claudia Ravaglia², Chiara Massaccesi¹, Vittorio D'Emilio¹, Gianluca Panella¹, Federica Fioretti¹, Emanuele Giovanni Conte¹, Guido Collina³, Riccardo Pela¹ and Venerino Poletti^{2,4}

Abstract

Introduction: Lung biopsy in asthmatic patients is justified in case of atypical presentations of asthma, when other differential diagnoses, such as hypersensitivity pneumonitis or eosinophilic granulomatosis with polyangiitis, could be possible or for research purposes.

Aim: We aim to describe the utility and the safety of TBLC (transbronchial lung cryobiopsy) in asthmatic patients, providing data on the pathological changes occurring in the airways and in the lung parenchyma.

Methods: We reviewed asthmatic patients that underwent TBLC, that eventually had only a final diagnosis of asthma

Results: Three patients were detected. TBLC described pathological abnormalities in peribronchiolar and alveolar spaces already well identified with SLB (surgical lung biopsy); the pathological information provided could be useful to better understand the pathobiology of the disease. Finally, we had no complications, confirming a satisfactory safety profile of TBLC.

Conclusion: We suggest the potential role of TBLC in asthmatic patients: its safety and its acceptable diagnostic accuracy lead to consider this procedure instead of SLB when histological changes in lung parenchyma are needed for the differential diagnosis. Furthermore, TLBC could be useful for research in the pathobiology of asthma and severe asthma.

with the risks.

Introduction

Lung biopsy is not routinely performed in the diagnosis of asthma. However, it could be justified in case of atypical presentations of asthma, including parenchymal alterations at the CT (Computed Tomography) scan, increased FeNO (Fractional Exhaled Nitric Oxide) or increased eosinophilic count despite high doses of systemic corticosteroids, respiratory failure or DL_{CO} (Diffusion Lung capacity for Carbon Monoxide) < 70% of predicted, autoantibodies positivity, coexisting autoimmune disease, positive family history for autoimmune disease, or when other differential diagnosis, such as hypersensitivity pneumonitis or eosinophilic granulomatosis with polyangiitis [1], could be considered. Moreover, lung biopsy could be useful for research purposes, to better understand the pathobiology of asthma, especially in case of a severe disease.

* Correspondence: scolella.pneumo@gmail.com

¹Pulmonology Unit, "C. & G. Mazzoni" Hospital, Ascoli Piceno, Italy Full list of author information is available at the end of the article

> © The Author(s), 2019 Open Access This article is distributed under the terms of the Creative Commons Attribution 4.0 International License (http://creativecommons.org/licenses/by/4.0/), which permits unrestricted use, distribution, and reproduction in any medium, provided you give appropriate credit to the original author(s) and the source, provide a link to the Creative Commons license, and indicate if changes were made. The Creative Commons Public Domain Dedication waiver (http://creativecommons.org/publicdomain/zero/1.0/) applies to the data made available in this article, unless otherwise stated.

(interstitial lung diseases) [6].

Literature about this topic is sparse since invasive pro-

cedures are not out of risks in asthmatic patients and

the benefits of the procedure are not always balanced

The first reports about the pathological changes in the

lung of asthmatic patients were post-mortem analyses and

afterwards similar results were reported with SLB (surgical

lung biopsy) [2] and TBB (transbronchial biopsy) [3]. It is

well known that SLB has safety disadvantages over con-

ventional TBB, despite the latter usually gives less diagnos-

tic information than SLB. The recently introduced TBLC

(transbronchial lung cryobiopsy) has the advantage to have

a higher diagnostic yield than conventional TBB, [4]

with a good pathological inter-observer agreement [5] but with a better safety profile than SLB; therefore,

nowadays TBLC has gained ground in the diagnostic algorithm of several thoracic diseases, especially in ILDs





Open Access

Colella et al. Multidisciplinary Respiratory Medicine

In this report, we describe the safety and the utility of TBLC in patients with an atypical presentation of asthma, providing additional evidences about the pathological picture of asthma and the safety of the procedure.

Methods

We retrospectively reviewed our database of patients suspected for ILD with a final diagnosis of asthma that underwent cryobiopsy from September 2016 to November 2018, and we selected three patients.

Demographic, clinical, functional, radiological and pathological data were retrospectively collected.

Blood tests such as blood count, renal function, liver function, autoantibodies and serum precipitines, were obtained in every patient.

The decision of taking a biopsy was made on the abnormalities seen on the high-resolution CT-scan, along with clinical features.

TBLC procedure: cryobiopsies were performed in the Pulmonary Unit of Ascoli Piceno. Procedures were performed in general anesthesia. Patients were always intubated with a rigid tube (tracheoscope 14, Storz, Tuttlingen, Germany) and maintained in spontaneous breathing. Fogarty balloon was placed in the selected segment in order to prevent and control bleeding. Biopsies were taken either with a 1.9 mm or with a 2.4 mm probe, that was pushed forward a flexible scope until the target biopsy site was reached, under fluoroscopic guidance. Freezing time was 5 s using the larger probe and 7 s using the smaller one. In each patient 1 to 5 biopsies were taken. Each biopsy was washed out in saline and then fixed in formalin. Afterward, samples were embedded in paraffin, orientating them properly in order to maximize the area for the analysis and eventually hematoxylin- eosine slides were prepared. Specific stains (i.e.: Ziehl Neelsen, PAS) were required when deemed necessary.

For each patient, the following pathological data were recorded:

- Small airways alterations, focusing on bronchial wall abnormalities
- Description of the peribronchiolar tissue
- Abnormalities of the alveolar spaces

Results

Demographic, clinical, functional, and radiological data are showed in Table 1.

Case n° 1

Clinical characteristics

Male, 37 years-old; he was referred for recurrent respiratory infections and cough.

No smoking history or previous toxic exposures. Allergies to acarus, olive and grasses were previously documented.

Blood tests were not relevant for any disease.

The PFTs (pulmonary function tests) showed a mild reduction of DL_{CO} and a moderate bronchial hyper-responsiveness to the methacholine challenge test.

The CT scan demonstrated peribronchiolar ground glass attenuation in the RUL (right upper lobe), in the lingula and in both the posterior segments of the lower lobes. A thickening of the bronchial walls was evident.

Bronchoalveolar lavage (BAL) showed a mixed neutrophilic and eosinophilic alveolitis. He was already under treatment with beclomethasone + formoterol 200/6 mcg, 2 puff bid.

Table 1 Clinical and radiological features

	1	2	3	
Sex	Μ	F	F	
Age	37	74	48	
Smoking Status	No	No	No	
Exposure	No	No	No	
Allergies	Acarus, olive, grasses	No	No	
Age onset asthma	37	74	33	
FEV ₁ (% pred)	84	120	86	
DL _{CO} (% pred)	74	62	68	
Blood tests	Not relevant	lgE: 211	Eosinophils: 0,80 × 10 ³ /mmc (11,5%) IgE: 442	
Asthma therapy	Beclomethasone/Formoterol 200/6 bid	Beclomethasone/Formoterol 100/6 2 puff bid	Os: Prednisone 5 mg qd; Fluticasone/Vilanterol 184/22 qd	
CT scan abnormalities	Peribronchiolar ground glass attenuation in the RUL, in the lingula and in both the posterior segments of the lower lobes. A thickening of the bronchial walls	Peribronchiolar ground glass opacities in the RUL, RLL, alveolar consolidations in the RLL and mediastinal lymphoadenopathies	Centrilobular micronodules and bronchiectasis in the medium lobe, in the right superior and inferior lobes	

RUL right upper lobe, RLL right lower lobe, LLL left lower lobe

Histology

*Bronchiolar wall: goblet metaplasia and eosinophilic infiltration of mucosa and submucosa. Thickening of the basal lamina.

*Peribronchiolar tissue: nodular lymphoid inflammation and scattered non-necrotizing granulomas (Fig. 1).

*Alveolar spaces: no inflammation.

Case n° 2

Clinical characteristics

Female, 74 years-old; she was referred for a suspect of ILD found during exams done for a hyper-eosinophilic syndrome. She complained cough and mild dyspnea.

No smoking history, no previous toxic exposures nor allergies were documented.

The PFTs showed a mild obstructive pattern, reversible to bronchodilators, with hyperinflation and a moderate reduction of DL_{CO} .

Increased IgE was the only abnormality detected in the blood tests.

The CT scan demonstrated peribronchiolar ground glass opacities in the RUL, RLL (right lower lobe), alveolar consolidations in the RLL and mediastinal lymphoadenopathies.

The BAL showed a lymphocytic alveolitis.

A diagnosis of bronchial asthma was eventually made, partially controlled with beclomethasone + formoterol 100/6 mcg, 2 puff bid.

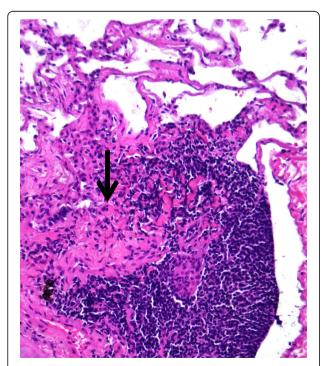

Fig. 1 Peribronchial alveolated tissue showing a small granuloma partly sorrounded by lymphoid tissue (H&E, mid power)

Histology

*Bronchiolar wall: goblet metaplasia and eosinophilic infiltration of mucosa and submucosa; thickening of the basal lamina.

*Peribronchiolar tissue: nodular lymphoid inflammation with scattered eosinophils.

*Alveolar spaces: mild lymphoid interstitial inflammation with scattered eosinophils; mild macrophage accumulation in the alveolar spaces.

Case n° 3

Clinical characteristics

Female, 48 years-old; she was referred for dry cough and shortness of breath. The patient did not report smoking history, nor previous toxic exposures nor allergies. Blood tests demonstrated peripheral eosinophilia and an increase of the IgE levels.

A diagnosis of intrinsic asthma was done at the age of 33 years and at the time of referral was being treated with prednisone 5 mg/qd + fluticasone/vilanterol 184/22 mcg + montelukast. She was also affected from paranasal sinusitis, treated with fluticasone furoate nasal spray.

The PFTs showed an obstructive pattern, not reversible to bronchodilator, with air trapping and a moderate reduction of DL_{CO} (FEV₁ 86%, FEV₁FVC 65%, RV 103%, DL_{CO} 68%- of predicted).

The CT scan demonstrated the presence of centrilobular micronodules and bronchiectasis in the medium lobe, in the right superior and inferior lobes.

The BAL showed an eosinophilic alveolitis.

Histology

*Bronchiolar wall: goblet metaplasia and eosinophilic and lymphocytic infiltration of mucosa and submucosa. A thickening of the basal lamina was evident. In the bronchiolar lumen accumulation of epithelial cells, eosinophils and mucous was detected.

*Peribronchiolar tissue: lymphocytic (with germinal center) and eosinophilic inflammation mainly around small vessels.

*Alveolar tissue: mild interstitial inflammation consisting of lymphocytes and scattered eosinophils.

Figure 2 shows the pathological and the radiological findings of case n°3.

A summary of BAL and pathological data is shown in Table 2.

We did not observe any periprocedural complication, nor asthma exacerbation.

Discussion

The knowledge of tissue abnormalities in severe asthmatic patients may provide useful information to understand the pathophysiology of the disease [7].

The histological characteristics of severe asthma [8, 9] could be characterized by small airways alterations

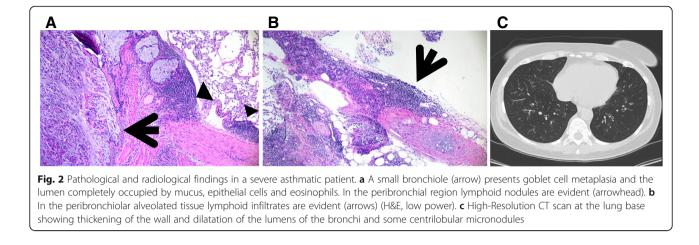

(in bronchiolar wall and in peribronchiolar tissue), parenchymal alteration with alveolar septal mononuclear infiltrates; non-necrotizing granulomas have also been reported.

Small-airways diseases refer to both the bronchiolar wall and to the peribronchiolar tissue and include mucus plugging, epithelial detachment or epithelial metaplasia, goblet cell metaplasia or hyperplasia, bronchiolar subepithelial thickening and fibrosis, smooth muscle hypertrophy or hyperplasia and mucous gland hypertrophy [3]. Alveolar septa may be enlarged by infiltration of different inflammatory cells, most frequently mononuclear ones.

Moreover, non- necrotizing granulomas could be found and are characteristics of a different entity, called "asthmatic granulomatosis" [1, 8]. This last pathologic entity was described firstly by Wenzel et al. [10]: from a clinical point of view, patients were prevalently females, with an adult-onset disease, a family history of autoimmunity, low DL_{CO}, disproportionately low FEF₂₅–75 predicted, persistent blood eosinophils (> 200 per millimeter), FENO greater than 30 ppb despite systemic CS use and suggestion to increased responsivity to non-steroidal immunosuppressive therapy; from a pathological point of view, poorly demarcated non-necrotizing granulomas were found, along with small airways changes and marked muscular wall hypertrophy with mucus plugs.

In our case series, TBLC allowed the description of the lung parenchyma and of the distal airways very similarly to SLB. TBLC specimens, because of their dimension and the well preservation of the tissue structure, allowed to obtain similar information of SLB. We found mainly goblet cells metaplasia in the bronchial wall and infiltration of eosinophils and lymphocytes in the mucosa and in the submucosa in the bronchial wall and in the peribronchiolar tissue, as it was already described in SLB [3]. About the lung parenchyma, compared to what has been described in the literature, we found a fewer degree of inflammation in the alveolar spaces: lymphocytic aggregates in one patient, mild lymphocytic inflammation in another and no inflammation in the remaining one. In one patient, non-necrotizing granulomas were also

Table 2 Summary of the BAL and pathological characteristics of each patient

Patient	BAL	Bronchiolar wall	Peribronchiolar tissue	Alveolar spaces	Vasculitis
1	Neutrophilic (72%) and eosinophilic (6%) alveolitis	Goblet metaplasia and eosinophilic infiltration of mucosa and submucosa; thickening of the basal lamina	Nodular lymphoid inflammation and scattered non- necrotizing granulomas	No inflammation	No
2	Lymphocytic (85%) alveolitis	Goblet metaplasia and eosinophilic infiltration of mucosa and submucosa; thickening of the basal lamina	Nodular lymphoid inflammation with scattered eosinophils	Mild lymphoid interstitial inflammation with scattered eosinophils; mild macrophage accumulation in the alveolar spaces	No
3	Eosinophilic (52%) alveolitis	Goblet metaplasia and eosinophilic and lymphocytic infiltration of mucosa and submucosa. A thickening of the basal lamina. In the bronchiolar lumen: accumulation of epithelial cells, eosinophils and mucous.	Lymphocytic and eosinophilic inflammation mainly around small vessels	Mild interstitial inflammation consisting of lymphocytes and scattered eosinophils	No

identified. Data on the histopathology of large airways are accumulating [11]. TBLC explores mainly the lung parenchyma and in this study we hypothesize that transbronchial cryobiopsy might be useful to identify subsets of patients with peculiar asthmatic changes (that suggests connection between asthma and autoimmunity) in small airways and lung parenchyma [3]. Furthermore, we found that, as it is for ILDs, TBLC has the potential role to give the same information of SLB, without jeopardizing patient's safety: we did not experience any complications in our patients, and this underlines the good safety profile of the procedure also in asthmatic patients [5]. Finally, we did not find any differences between the pathological picture of asthma and severe asthma; however, these results need to be confirmed in larger studies.

Conclusion

On the basis of our experience, TLBC can be considered in asthmatic patients without additional risks, but our results need to be confirmed on a larger scale. Furthermore, the role of histology in predicting the course or how could help in the management of asthma is still not clearly defined, thus it seems reasonable to consider lung biopsy mainly when other diseases have to be ruled out; obviously, the procedure that combines less invasiveness and higher capacity to provide enough material for morphological analysis – such as TBLC- should be preferred.

Abbreviations

BAL: Broncho Alveolar Lavage; CT: Computed Tomography; DL_{CO}: Diffusion Lung capacity for Carbon Monoxide; FeNO: Fractional Exhaled Nitric Oxide; ILDs: Interstitial Lung Diseases; PFTs: Pulmonary Function Tests; RLL: Right Lower Lobe; RUL: Right Upper Lobe; SLB: Surgical Lung Biopsy; TBB: Transbronchial Biopsy; TBLC: Trans Bronchial Lung Cryobiopsy

Acknowledgements

None.

Funding

No funding was received.

Availability of data and materials

No statistical analysis performed, only a descriptive analysis was made of the reported cases.

Authors' contributions

SC drafted the manuscript, collected the data and wrote the final version of the manuscript. CR participated in writing the paper and helped in the analysis of data. CM, VDE, GP and FF helped in the data collection and in the analysis of data. GC carried out the pathological analysis. RP partecipated in the design and in the coordination of the study. VP conceived of the study, and participated in its design and coordination and helped to draft the manuscript. All authors read and approved the final manuscript.

Ethics approval and consent to participate

Since it is a retrospective analysis, no ethical committee approval was required.

Consent for publication

All patients gave the consent to treat their data anonimously.

Competing interests

The authors declare that they have no competing interests. RP is a member of the Editorial Board of *Multidisciplinary Respiratory Medicine*.

Publisher's Note

Springer Nature remains neutral with regard to jurisdictional claims in published maps and institutional affiliations.

Author details

 ¹Pulmonology Unit, "C. & G. Mazzoni" Hospital, Ascoli Piceno, Italy.
²Department of Thoracic Diseases, "GB. Morgagni" Hospital, Forlì, Italy.
³Pathology Department, "C. & G. Mazzoni" Hospital, Ascoli Piceno, Italy.
⁴Department of Respiratory Diseases and Allergy, Aarhus University Hospital, Aarhus, Denmark.

Received: 12 November 2018 Accepted: 13 February 2019 Published online: 08 April 2019

References

- 1. Doberer D, Trejo Bittar HE, Wenzel SE. Should lung biopsies be performed in patients with severe asthma? Eur Respir Rev. 2015;24(137):525–39.
- Trejo Bittar HE, Doberer D, Mehrad M, Strollo DC, Leader JK, Wenzel S, et al. Histologic Findings of Severe/Therapy-Resistant Asthma from Video-assisted Thoracoscopic Surgery Biopsies. Am J Surg Pathol. 2017;41(2):182–8.
- Balzar S, Wenzel SE, Chu HW. Transbronchial biopsy as a tool to evaluate small airways in asthma. Eur Respir J. 2002;20(2):254–9.
- Ravaglia C, Bonifazi M, Wells AU, Tomassetti S, Gurioli C, Piciucchi S, et al. Safety and Diagnostic Yield of Transbronchial Lung Cryobiopsy in Diffuse Parenchymal Lung Diseases: A Comparative Study versus Video-Assisted Thoracoscopic Lung Biopsy and a Systematic Review of the Literature. Respiration. 2016;91(3):215–27.
- Tomassetti S, Wells AU, Costabel U, Cavazza A, Colby TV, Rossi G, et al. Bronchoscopic Lung Cryobiopsy Increases Diagnostic Confidence in the Multidisciplinary Diagnosis of Idiopathic Pulmonary Fibrosis. Am J Respir Crit Care Med. 2016;193(7):745–52.
- Hetzel J, Maldonado F, Ravaglia C, Wells AU, Colby TV, Tomassetti S, et al. Transbronchial Cryobiopsies for the Diagnosis of Diffuse Parenchymal Lung Diseases: Expert Statement from the Cryobiopsy Working Group on Safety and Utility and a Call for Standardization of the Procedure. Respiration. 2018;95(3):188–200. https://doi.org/10.1159/000484055.
- Trejo Bittar HE, Yousem SA, Wenzel SE. Pathobiology of severe asthma. Annu Rev Pathol. 2015;10:511–45.
- Carroll N, Elliot J, Morton A, James A. The structure of large and small airways in nonfatal and fatal asthma. Am Rev. Respir Dis. 1993;147:405–10.
- Poletti V. Eosinophilic bronchiolitis: is it a new syndrome? Eur Respir J. 2013; 41(5):1012–3.
- Wenzel SE, Vitari CA, Shende M, Strollo DC, Larkin A, Yousem SA. Asthmatic granulomatosis: a novel disease with asthmatic and granulomatous features. Am J Respir Crit Care Med. 2012;186(6):501–7.
- 11. Menzella F, Lusuardi M, Galeone C, Facciolongo N. Bronchial thermoplasty and the role of airway smooth muscle: are we on the right direction? Ther Clin Risk Manag. 2017;13:1213–21.

Ready to submit your research? Choose BMC and benefit from:

- fast, convenient online submission
- thorough peer review by experienced researchers in your field
- rapid publication on acceptance
- support for research data, including large and complex data types
- gold Open Access which fosters wider collaboration and increased citations
- maximum visibility for your research: over 100M website views per year

At BMC, research is always in progress.

Learn more biomedcentral.com/submissions

